



Severe hammertoe deformity with early ulceration distal plantar toe. She has h/o traditional surgery before coming to see me. Treatment was MIS minimal incision osteotomy to correct the deformity. Immediate weightbearing.



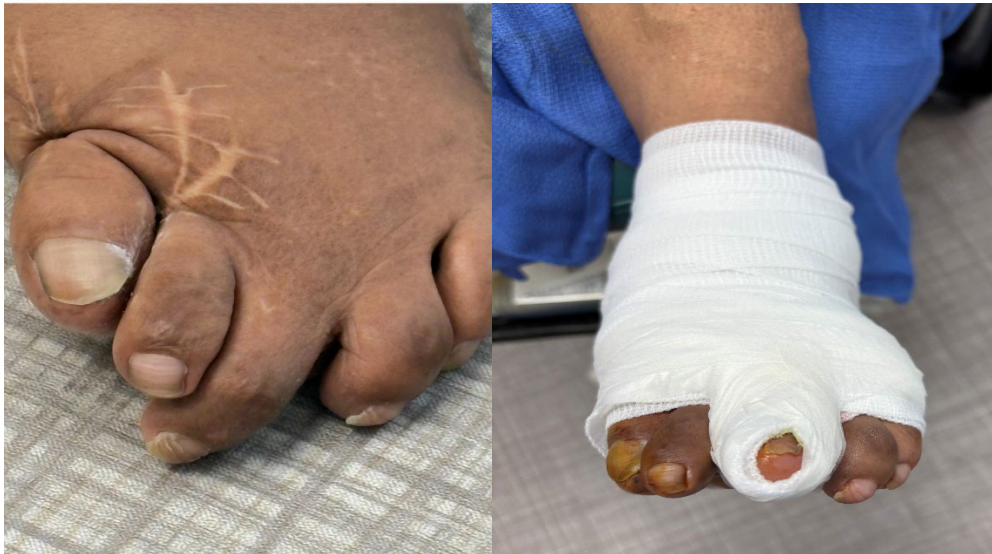

Six days post operation



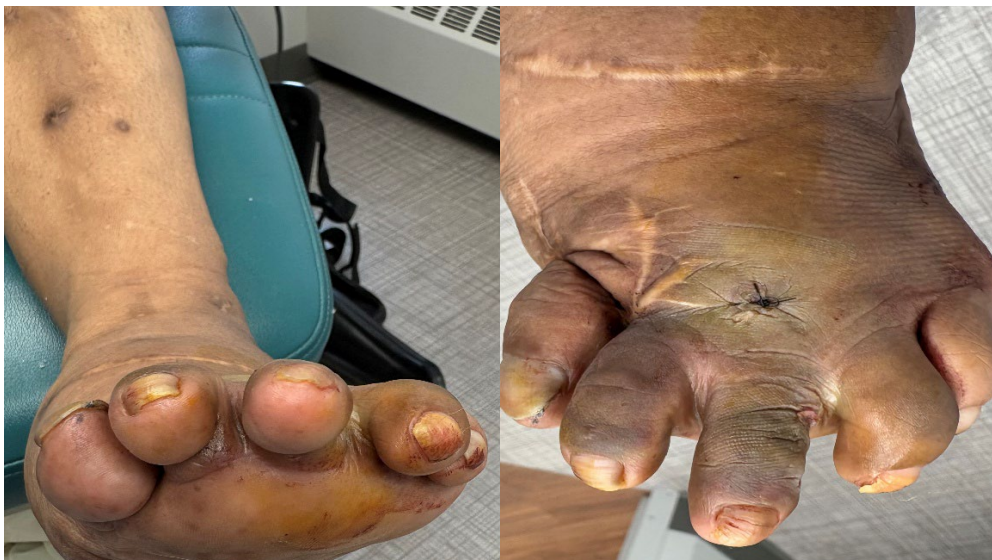

Note how straight the toe is and minimal swelling. No scar tissue